REPRODUCTIVE

ORIGINAL RESEARCH

Effects of hexavalent chromium on reproductive functions of male adult rats

Neila Marouani², Olfa Tebourbi², Sami Mahjoub³, Mohamed Tahar Yacoubi⁴, Mohsen Sakly², Moncef Benkhalifa^{5,6}, Khémais B. Rhouma^{1,2} ²Laboratory of Integrated Physiology, Faculty of Sciences, Bizerte, Jarzouna, ³Maternity and Neonatology Center in Rabta of Tunis; ⁴Department of Anatomy and Pathological Cytology, Farhat Hached University Hospital, Sousse, Tunisia; ⁵ATL R&D, Reproductive Biology and Genetics Laboratory, Paris La Verrière, France;⁶ Unilabs Group Geneva, Switzerland

Received: 2 May 2011; accepted: 10 March 2012

SUMMARY

Hexavalent chromium is an environmental contaminant which may be associated with reproductive abnormalities in male rats. In the present study, we examined the effect of hexavalent chromium on male reproductive function of rats. Male Wistar rats received a daily intraperitoneal injection of potassium dichromate (1 or 2 mg/kg body weight) for fifteen consecutive days. A decrease in testis weight and an increase in seminal vesicles and prostate weights were demonstrated after chromium treatment. Moreover, a dose-dependent increase in blood and testis chromium levels as well as an increase in FSH and a decrease in LH and testosterone serum levels were detected in treated rats. Histological analysis revealed pronounced

¹Coresponding author: Faculté des Sciences de Bizerte, 7021 Jarzouna, Bizerte, Tunisia; e-mail: khemais.benrhouma@fsb.rnu.tn

Copyright © 2012 by the Society for Biology of Reproduction

morphological alterations with enlarged intracellular spaces, tissue loosening and dramatic loss of gametes in the lumen of the seminiferous tubules of treated rats. In addition, a decreased sperm motility and number of epididymal spermatozoa together with an increased sperm abnormality rate was found in chromium-treated rats in comparison to controls. In rats receiving the higher chromium dose, histological images presented considerably increased areas filled with seminal vesicle and prostate secretions. The mucosal crypts of seminal vesicles and the typical invaginations of prostate were altered. The results suggest that subacute treatment of potassium dichromate promotes reproductive system toxicity and affects testicular function of adult male rats. *Reproductive Biology 2012* **12** *2: 119–133*.

Key words: testis, sperm quality, seminal vesicle, prostate, hexavalent chromium, rats

INTRODUCTION

Chromium is a naturally occurring element found in rocks, volcanic dust and gases, soils as well as plants and animals. It is commonly used in three basic industries: metallurgical, chemical and refractory which leads to environmental pollution [14]. Concentrations of chromium in surface water have been increasing since 1999, with 275 μ g/L being recorded near salmon spawning areas in the USA [9]. Although residual chromium in the aquatic environment has been an increasingly important issue and extensive preventive measures have been taken recently, some regional concentrations of chromium have exceeded the provisional guideline value (50 μ g/L) proposed by WHO [35]. In addition, electronic devices with flat panel displays and cathode-ray TV tubes contain significant amounts of chromium, as well as many other heavy metals, which, when disposed of by land-fill or incineration, can lead to potential human health toxicity and ecotoxicity [18].

Chromium can exist in several oxidation states ranging from -2 to +6, of which the trivalent (III) and hexavalent (VI) forms are of biological

importance [31]. The two main hexavalent chromium forms dominant in the environment (CrO_7^- and Cr_2O_4^-) can readily cross cellular membranes with the help of nonspecific anion carriers, whereas trivalent form is poorly transported across membranes. Once inside the cell, the hexavalent form is ultimately reduced to the trivalent form through the formation of reactive intermediates like pentavalent and tetravalent forms [6]. The trivalent form complexes with intracellular macromolecules including genetic material and is ultimately responsible for the toxic and mutagenic capacities of chromium [9]. These compounds are not biodegradable and accumulate in the environment resulting in indirect and direct toxic effects to living beings [17].

Hexavalent chromium is 100–1000 times more toxic than the most common trivalent compounds [31]. It is usually linked with oxygen and is a strong oxidizing agent. It is widely known to cause allergic dermatitis as well as toxic and carcinogenic effects in humans and animals [33]. Chromium VI induced acute and chronic toxicity, neurotoxicity, dermatotoxicity, genotoxicity, carcinogenicity, immunotoxicity and general environmental toxicity [17, 33]. Soluble and insoluble chromium VI salts have been demonstrated to induce morphological and neoplastic transformation and mutagenicity in human and murine cells [23]. Exposure to chromium VI has been reported to cause reproductive toxicity in human and laboratory animals [4, 15, 32]. A decreased sperm cell count and motility as well as increased follicle stimulating hormone (FSH) serum concentration were found in men employed in electroplating [20]. Moreover, a decreased concentration of sperm cells and increase in abnormal spermatozoa were observed in mice [1], rats [15], rabbits [37] and bonnet monkeys [32] treated/ exposed to chromium.

In the current study, we have examined the effects of subacute treatment of chromium VI on different reproductive parameters of adult male rats. The examined parameters included weight and histological analysis of testis, seminal vesicles and prostate, sperm motility and morphology as well as determination of serum concentrations of luteinizing hormone (LH), follicle stimulating hormone (FSH) and testosterone (T). In addition, chromium content in blood and testis was studied.

MATERIALS AND METHODS

Animals and reagents

Two-month-old Wistar male rats (150–200 g) purchased from Siphat-Tunis were used in the present study. Rats were housed under controlled conditions of temperature $(22\pm1^{\circ}C)$ with a day/night cycle (light from 8:00 to 20:00). Food and water were provided ad libitum. Chromium VI as potassium dichromate (K₂Cr₂O₇) was purchased from Merck (Darmstadt, Germany). Earles' medium was obtained from Gibco-BRL (Paisley, Scotland, UK). Rats were randomly divided into three groups: 1/LD rats receiving daily 1 mg of potassium dichromate/kg of body weight (b.wt; ip) dissolved in sterile distilled water (n=13); 2/ HD rats – receiving daily 2 mg of potassium dichromate/kg b.wt, ip (n=12) and 3/ control rats (C group) receiving distilled water (vehicle; n=14). The doses were selected from results of a preliminary experiment. Rats were weighed daily throughout the experiment. After fifteen days of treatment, animals were sacrificed by decapitation; the left testis, the seminal vesicles and the prostate were dissected and weighed. The fifteen-day treatment was selected due to the duration of one seminiferous cycle (13.2 days) in albino rats [31]. Animals were cared for in compliance with the Tunisian code of practice for the Care and Use of Animals for Scientific Purposes. The experimental protocols were approved by the Faculty Ethics Committee (Faculty of Sciences, Bizerte, Tunisia).

Chromium estimation

The testis was grinded in a mixture of $HNO_3/HClO_4$ (1:1). The residue was dissolved with 25 ml of nitric acid solution (0.2 ml HNO_3 in 100 ml ultrapure water). The solution aliquots were used to estimate chromium using an atomic absorption spectrometer (Perkin-Elmer 306) at 357.9 nm wavelength. The values are expressed as $\mu g/g$ fresh weight. Blood chromium was directly quantified after dilution with distilled deionized water [5]. The values are expressed as $\mu g/ml$ of blood. The laboratory glass wares used for testis

and blood collection and processing were soaked overnight in analytical grade nitric acid and washed three times with deionized water.

Sperm preparation

Cauda of epididymis and the initial part of the spermiduct were minced and homogenized in 1ml of NaCl 0.9% with 0.5% of Triton X-100 [8] to produce epididymal sperm suspensions. The sperm suspension was incubated for 10 min at 37°C to promote the release of sperm into the medium. Sperm motility was determined in haemocytometer (Buerker, Germany; [19]). The sperm motility was determined by counting progressive, non progressive and immotile spermatozoa in the same field. The count was repeated five times for each sample to minimize the error. To assess the number of abnormal sperm, sperm suspension was pipetted onto the glass plate, dried, fixed in methanol for 5 min and stained with 1% eosin. The morphology of spermatozoa was evaluated under a light microscope and spermatozoa were classified according to Wyrobek and Bruce [36]. To assess the incidence of abnormalities in head, neck/midpiece and tail, at least 500 spermatozoa were observed per rat under 400×magnification.

Enzyme- linked immunosorbent assay and radioimmunoassay

The serum FSH, LH and testosterone were determined in the same male rats used for the examination of relative weight of testes, seminal vesicles and prostate. After decapitation, trunk blood was collected, centrifuged (500×g, 10 min, 4°C) and serum stored at -80°C until analysis. FSH and LH concentrations were determined in duplicate using an enzyme immunoassay system (enzymelinked immunosorbent assay, ELISA) with commercial kits (BiotrakTM from Amersham Biosciences, UK). Peptide hormone levels are expressed as ng/ml. The cross-reactivity of rLH to rFSH was <0.016%. The cross reactivity of rFSH to rLH was <0.17%. The sensitivity of rLH and rFSH assay was respectively 0.1 ng/ml and 8.66 ng/ml. Testosterone level, expressed as ng/ml, was determined in duplicate using a radioimmunoassay (RIA) kit (Immunotech, France). The sensitivity of the testosterone assay was 0.025 ng/ml.

Group	Sperm number ×10 ⁶ /ml	Sperm motility (%)	Sperm abnormality (%)
Control group	19.3±1.6 ^a	39.2±4.0ª	4.5±0.8ª
LD group	11.0±1.3 ^b	28.2±2.6 ^b	8.4±1.2 ^b
HD group	6.7±1.0°	24.9±2.8 ^b	13.9±1.0°

Table 1. Effect of chromium treatment on the number, motility and morphology of epididymal spermatozoa (mean±SEM) in adult rats

n=14; different superscripts depict significant differences (p< 0.05)

Histological analysis

The testis, seminal vesicles and prostate were fixed overnight at room temperature by direct immersion in 4% paraformaldehyde in 0.1M phosphate buffer, pH 7.4. The samples were dehydrated with ethanol and toluene series and embedded in paraffin. Serial sections (4 μ m) were mounted on gelatin-coated glass slides cut and stained with haematoxylin and eosin.

Statistical analysis

Data were analyzed using Stat View 512⁺ Software (Abacus Concept, Inc. Calabasas, CA, USA). Differences among groups were measured using one-way analysis of variance (ANOVA) followed by the Student–Newman–Keuls as post hoc test. The results were expressed as means±SEM and differences were considered statistically significant at p<0.05.

RESULTS

No cases of mortality and abnormal behavior as well as no macroscopic injuries were observed in the examined rats. The fifteen-day chromium treatment caused a significant decrease in relative weight of the testis in both LD (18%) and HD (24%) groups in comparison to the control group.

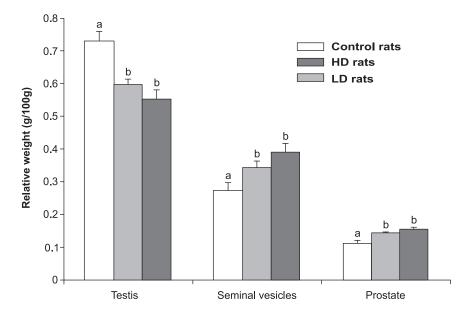

Figure 1. Effect of chromium treatment on the testis, seminal vesicles and prostate relative weight (mean \pm SEM) in male adult rats (n=12–14). Different superscripts depict significant differences among groups (p< 0.05)

In contrast, a significant increase in relative weight of seminal vesicles (LD: 26%; HD: 43%) and prostate (LD: 26%; HD: 35%) was observed in these animals (fig. 1). A higher concentration of chromium was found in blood (LD: $0.057\pm0.004 \ \mu g/ml$; HD: $0.087\pm0.013 \ \mu g/ml$) and testis (LD: $0.286\pm0.030 \ \mu g/g$; HD: $0.423\pm0.017 \ \mu g/g$) of treated than control rats (blood: $0.027\pm0.004 \ \mu g/ml$; testis: $0.130\pm0.046 \ \mu g/g$; fig. 2).

The quality of sperm from caudal epididymis was severely affected (tab. 1). The number of epididymal spermatozoa and epididymal sperm motility were significantly decreased in chromium-treated rats compared to those of the control group. In contrast, the incidence of abnormal spermatozoa was significantly higher in LD and HD rats compared to control rats. Light microscopy revealed the signs of active spermatogenesis in the seminiferous tubules of untreated rats (fig. 3A). In contrast, a dramatic reduction of spermatozoa number in the lumen of the seminiferous tubules was found in HD rats. This was accompanied by the disappearance

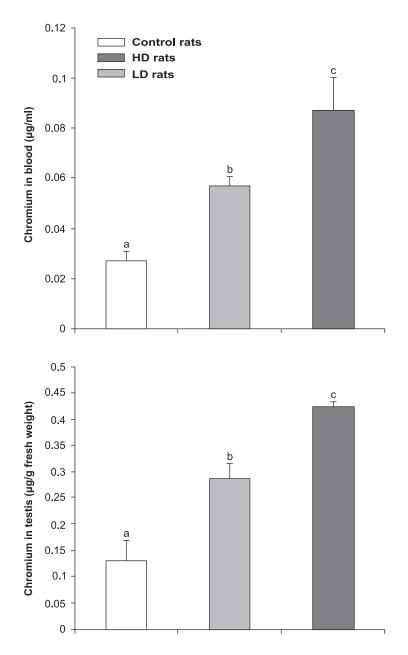

Figure 2. Chromium content (mean \pm SEM) in the blood and testis after intraperitoneal administration of chromium VI in male adult rats (n=10). Different superscripts depict significant differences among groups (p< 0.05)

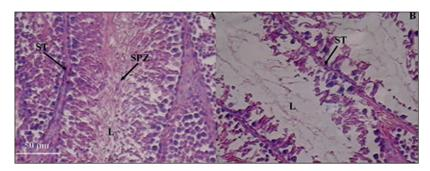

Figure 3. Photomicrographs of testicular sections of control (A) and chromiumtreated (B) rats. The treated rats received 2 mg/kg body weight of potassium dichromate (ip). L: lumen; ST: seminiferous tubule; SPZ: spermatozoa.

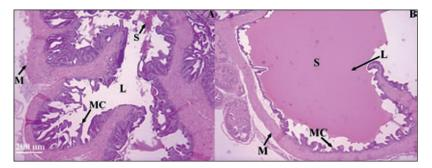

Figure 4. Photomicrographs of seminal vesicle sections of control (A) and chromium-treated rats (B). L: lumen; M: muscular layer; MC: mucosal crypt; S: secretion.

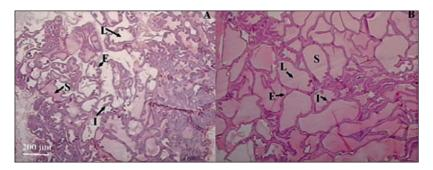

Figure 5. Photomicrographs of prostate sections of control (A) and chromium-treated rats (B). L: lumen; E: epithelium; I: invagination; S: secretion.

Group	Testosterone (ng/ml)	FSH (ng/ml)	LH (ng/ml)
Control group	1.6±0.1ª	25.6±2.8 ª	3.3±0.2ª
LD group	$0.8{\pm}0.1^{b}$	35.6±1.8 ^b	2.5±0.1 ^b
HD group	0.5±0.1°	71.9±17.5°	1.6±0.2°

Table 2. Effect of chromium treatment on testosterone, FSH and LH serum level (mean±SEM) in male adult rats

n=6 rats per group; different superscripts depict significant differences (p< 0.05)

of the Sertoli cells (fig. 3B). The effect of chromium in the LD group was less pronounced than in the HD group (data not shown).

A remarkable increase in seminal vesicle secretion was observed in HD rats. In addition, epithelial cells became short and the muscle layer surrounding the epithelium became thinner (fig. 4B). Some morphological alterations enhancing the luminal space were observed in the mucosal crypts of HD rats (fig. 4B) when compared to those of control rats (fig. 4A). In LD rats, the seminal vesicle modifications were less pronounced than in HD rats (data not shown). In prostate parenchyma of HD rats the cell height of epithelium was smaller than in control rats and lacked the typical invaginations (fig. 5A). Moreover, the alveolar lumen of HD prostate was filled with secretion (fig. 5B). Chromium treatment significantly (p<0.05) diminished serum testosterone and LH levels in a dose-dependent manner. In contrast, serum FSH was significantly higher in the LD group compared to the control group and in the HD group compared to the LD group (tab. 2).

DISCUSSION

Our results showed that fifteen-day exposure of adult male rats to chromium induced reproductive toxicity. The relative weight of testis, the number of epididymal spermatozoa and sperm motility were reduced in chromium-treated rats. Similar to previously published data [21, 30], serum and testis

chromium levels increased in a dose-dependent manner in treated rats, confirming the absorption of the metal after ip administration.

Moreover, histological changes were observed in the gonads of treated animals, including enlarged intracellular spaces resulting from the disappearance of Sertoli cells as well as a dramatic loss of gametes in the lumen of the seminiferous tubule. This might be caused by the disruption of the blood-testis barrier with a consequent metal accumulation in tissue [2]. Changes in the permeability of the blood-testis barrier [24] and alterations in testicular and epidydimal histoarchitecture [25] were also demonstrated in mice exposed to chromium. In rats [22] and humans [12], the number of Sertoli cells is correlated with spermatogenesis level and testicular weight. Previous studies have demonstrated that in rats chromium had caused testicular atrophy, reduced sperm count and motility [2, 25] and induced degenerative changes in seminiferous epithelium and Leydig cells [2, 15].

The present study showed that the sperm abnormality level was significantly higher in chromium-exposed rats than in control animals. Our animal model corroborated epidemiological findings on the increased prevalence of sperm abnormalities among workers occupationally exposed to chromium compounds [4]. Although it has been demonstrated that sperm morphology is genetically controlled by complex autosomal and Y specific genes [13], oxygen-dependent mechanisms are clearly important factors [29]. Spermatogonial cells with gross DNA damage may be naturally eliminated, while cells with more subtle defects may survive and are finally reflected as abnormal sperm [36]. Excessive generation of reactive oxygen species (ROS) in semen may be associated with reduced sperm fertilizing potential and impaired sperm metabolism, morphology, and motility [28]. Therefore, ROS generated during chromium VI reduction may induce lipid oxidative damage and may reduce spermatozoa motility by affecting phosphorylation of axonemal proteins essential for spermatozoa movement [7, 16].

Testicular activity is governed by gonadotrophic hormones, FSH and LH [20]. In our study, serum LH and testosterone levels were significantly decreased and FSH level was increased in rats treated with chromium for fifteen days. It is possible that Sertoli cells of treated animals failed to produce inhibin which provided a negative feedback on FSH secretion

[34]. During intracellular reduction of chromium VI, the pentavalent form of chromium is produced; chromium V is known to disrupt the blood-testis barrier and affect the functional properties of Sertoli cells [24], which leads to decreased inhibin production and reduced negative feedback on the hypothalamic-pituitary axis [34].

Semen data in humans and animals exposed to chromium clearly indicate a drastic depletion in sperm counts, which may lead to male infertility [3, 27]. The decrease in sperm count by chromium may be related to disruption in steroidogenesis and changes in serum gonadotropin and testosterone levels [15, 27]. Previous studies on chromium-exposed rats [2, 3] demonstrated that low sperm count and low serum LH level were associated with decreased activities of testicular Δ^5 3 β -hydroxy steroid dehydrogenase (3 β -HSD) and 17 β -hydroxy steroid dehydrogenase (17 β -HSD), enzymes responsible for testosterone synthesis. Moreover, studies on virile oligospermics have shown a correlation between a high serum FSH level and a low sperm count [26].

It is of interest that the relative weights of seminal vesicles and prostate were higher in rats exposed to chromium compared to untreated animals. Moreover, the histological images of seminal vesicle and prostate of chromium-treated animals displayed enlarged areas filled with secretions. This could be caused by the generation of reactive intermediates and inflammation which was related to chromium VI toxicity [11]. In addition, testosterone was reported to be essential for the maintenance of height of the mucosal epithelium cells important for seminal vesicle and prostate functions. This steroid was also found to affect the function of smooth muscle in the ductus deferens and seminal vesicles [10]. In conclusion, our results demonstrated that subacute treatment of male rats with chromium VI caused reproductive system toxicity. More studies are required to understand the mechanism underlying this toxicity.

ACKNOWLEDGEMENTS

The authors thank B. Azib for his excellent technical assistance. This work is supported by the Tunisian Ministry of Scientific Research and Technology.

REFERENCES

- 1. Acharya UR, Mishra M, Tripathy RR, Mishra I **2006** Testicular dysfunction and antioxidative defense system of Swiss mice after chromic acid exposure. *Reproductive Toxicology* **22** 87-91.
- Chandra AK, Chatterjee A, Ghosh R, Sarkar M, Chaube SK 2007 Chromium induced testicular impairment in relation to adrenocortical activities in adult albino rats. *Reproductive Toxicology* 24 388-396.
- 3. Chowdhury AR **1995** Spermatogenic and steroidogenic impairment after chromium treatment in rats. *Indian Journal of Experimental Biology* **33** 480-484.
- 4. Danadevi K, Rozati R, Reddy PP, Grover P 2003 Semen quality of Indian welders occupationally exposed to nickel and chromium. *Reproductive Toxicology* 17 451-456.
- 5. Davidson IW, Secrest WL **1972** Determination of chromium in biological materials by atomic absorption spectrometry using a graphite furnace atomizer. *Analytical chemistry* **44** 1808-1813.
- 6. De Flora S, Bagnasco M, Serra D, Zanacchi P **1990** Genotoxicity of chromium compounds. *Mutation Research* **2** 99-172.
- De Lamirande E, Gagnon C 1992 Reactive oxygen species and human spermatozoa.
 I. Effects on the motility of intact spermatozoa and on sperm axonemes. *Journal of Andrology* 13 368-78.
- 8. Faqi AS, Dalsenter PR, Mather W, Heinrich-Hirsh B, Chahoud I **1998** Reproductive toxicity and tissue concentration of 3, 3' 4, 4' tetrachlorobiphenyl (PCB 77) in male adult rat. *Human Experimental Toxicology* **17** 151-156.
- Farag AM, May T, Marty GD, Easton M, Harper DD, Little EE, Cleveland L 2006 The effect of chronic chromium exposure on the health of Chinook salmon (*On-corhynchus tshawytscha*). Aquatic Toxicology 76 246-257.
- Fawcett DW 1986 Male reproductive system. In A Textbook of Histology 11th edition, pp 796-850. Eds Bloom W, Fawcett D-W. WB Saunders, Philadelphia, USA.
- Fleet JC, Golemboski KA, Kietert RR, Andrews GK, McCormick CC 1990 Induction of hepatic metallothionein by intraperitoneal metal injection: an associated inflammatory response. *American Journal of Physiology* 258 G926-G933.
- 12. Johnson L, Zane RS, Petty CS **1984** Quantification of the human Sertoli cell population/its distribution, relation to germ cell numbers and age related decline. *Biology of Reproduction* **31** 785-795.
- 13. Krazanowska H **1976** Inheritance of sperm head abnormalities types in mice and the role of Y-chromosomes. *Genetics Research* **28** 189-198.
- 14. Kumar R **1987** *Environmental pollution and health hazards in India*. Ashish Publishing House, New Delhi, India.
- 15. Li H, Chen Q, Li S, Yao W, Li L, Shi X, Wang L, Castranova V, Vallyathen V, Ernst E, Chen C 2001 Effect of Cr (VI) exposure on sperm quality: Human and animal studies. *The Annals of Occupational Hygiene* 45 505-511.

- 16. Li ZH, Li P, Dzyuba B, Randak T 2010 Influence of environmental related concentrations of heavy metals on motility parameters and antioxidant responses in sturgeon sperm. *Chemico-Biological Interactions* 188 473-477.
- 17. Li ZH, Li P, Randak T 2011 Evaluating the toxicity of environmental concentrations of waterborne chromium (VI) to a model teleost, oncorhynchus mykiss: a comparative study of in vivo and in vitro. *Comparative Biochemistry and Physiology Part* C 153 402-407.
- Lim SR, Schoenung JM 2010 Human health and ecological toxicity potentials due to heavy metal content in waste electronic devices with flat panel displays. *Journal* of Hazardous Materials 177 251-259.
- 19. Majumder GC, Biswas R **1979** Evidence for the occurrence of ecto (adenosine triphosphatase) in rat epididymal spermatozoa. *Biochemical Journal* **183** 737-743.
- 20. Multinger L, Thonneau P, Ducot B, Clavert A, Spir A 1996 Pesticides and male fertility: Current Knowledge and epidemiological approach. In *Research in male gametes production and quality*, pp 159-165. Eds Hamamah S, Mieusset R. IN-SERM.
- 21. Murthy RC, Junaid M, Saxena DK **1991** Ovarian dysfunction in mice following chromium (VI) exposure. *Toxicology Letters* **89** 147-154.
- 22. Orth JM, Gunsalvs GL, Lamperti AA **1988** Evidence from Sertoli cell depleted rats indicates that spermatid number in adults depends on number of Sertoli cells produced during perinatal development. *Endocrinology* **122** 787-94.
- 23. Patierno SR, Banh D, Landolph JR 1988 Transformation of C3H/10T1/2 mouse embryo cells to focus formation and anchorage independence by insoluble lead chromate but not soluble calcium chromate: relationship to mutagenesis and internalization of lead chromate particles. *Cancer Research* 48 5280-5288.
- 24. Pereira ML, Santos TM, das Neves RP, Costa FG, de Jesus JP 2002 Cr (V) involvement in the toxicity pathway of testicular damage. *Asian Journal of Andrology* 4 153-155.
- 25. Pereira ML, das Neves RP, Oliveira H, Santos TM, de Jesus JP 2005 Effect of Cr (V) on reproductive organ morphology and sperm parameters: an experimental study in mice. *Environmental Health* 27 4-9.
- 26. Rosen SW, Weintraub BD **1971** Monotropic increase of serum FSH correlated with low sperm count in young men with idiopathic oligospermia and aspermia. *Journal of Clinical Endocrinology and Metabolism* **32** 410-416.
- 27. Saxena DK, Murthy RC, Lal B, Srivastava RS, Chandra SV **1990** Effect of hexavalent chromium on testicular maturation in the rat. *Reproductive Toxicology* **4** 223-228.
- Shiva M, Gautam AK, Verma Y, Shivgotra V, Doshi H, Kumar S 2011 Association between sperm quality, oxidative stress, and seminal antioxidant activity. *Clinical Biochemistry* 44 319-324.
- 29. Sikka SC **1996** Oxidative stress and role of antioxidants in normal and abnormal sperm function. *Frontiers in Bioscience* **1** 78-86.

- 30. Sipowicz MA, Anderson LM, Utermahlen WEJ, Issaq HJ, Kasprzak KS 1997 Uptake and tissue distribution of chromium (III) in mice after a single intraperitoneal or subcutaneous administration. *Toxicology Letters* 93 9-14.
- Stoecker JB 2004 Chromium. In *Elements and their compounds in the environment* 2nd edition, pp 709-729. Eds Merian E, Anke M, Ihnat M, Stoeppler M. Copyright, Weinheim, Germany.
- 32. Subramanian S, Rajendiran G, Sekhar P 2006 Reproductive toxicity of chromium in adult bonnet monkeys (Macaca radiata Geoffrey). Reversible oxidative stress in the semen. *Toxicology and Applied Pharmacology* 215 237-249.
- 33. Von Burg R, Liu D **1993** Chromium and hexavalent chromium. *Journal of Applied Toxicology* **13** 225-230.
- 34. Weinbauer GF, Barlett JMS, Fingscheid U, Tsonis CG, de Kretser DM, Nieschlag E 1989 Evidence for a major role of inhibin in the feedback control of FSH in the male rat. *Journal of Reproduction and Fertility* 85 355-362.
- 35. WHO **2003** *Guidelines for Drinking-Water Quality*. World Health Organization, Geneva, Switzerland.
- 36. Wyrobek AJ, Bruce WR 1975 Chemical induction of sperm abnormalities in mice. Proceedings of the National Academy of Sciences of the United States of America 72 4425-4429.
- 37. Yousef MI, El-Demerdash FM, Kamil KI, Elaswad FAM 2006 Ameliorating effect of folic acid on chromium (VI)-induced changes in reproductive performance and seminal plasma biochemistry in male rabbits. *Reproductive Toxicology* 21 322-328.